

ELECTROCARDIOGRAPHIC REPORT

NAME: Larson, Rodney L.

PHYSICIAN: _____

AGE/SEX : 58/M

DATE/TIME : 08-28-2014

10mm/mV 25mm/s HF·DF

HR: _____

10mm/mV 25mm/s HF·DF

HR: _____

10mm/mV 25mm/s HF·DF

HR: _____



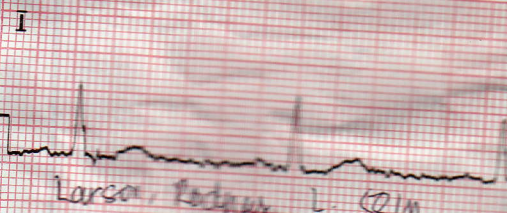

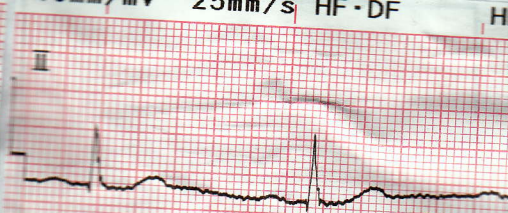

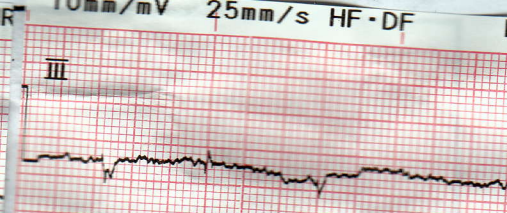

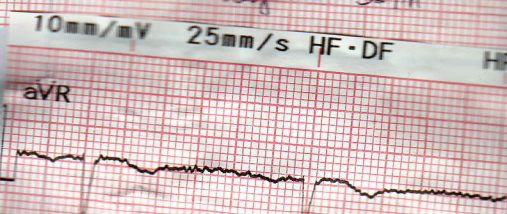

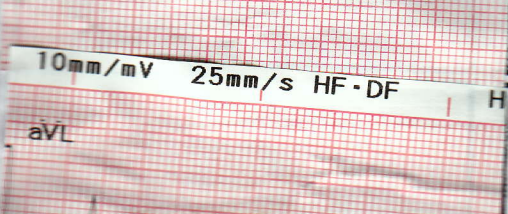

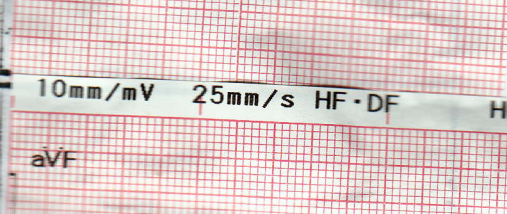

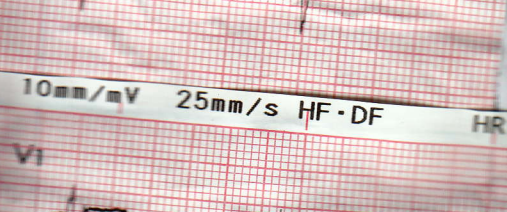

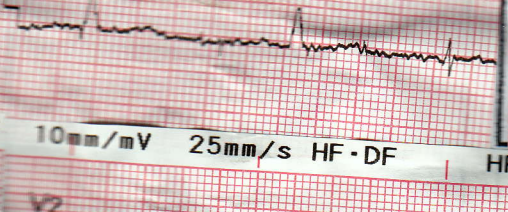

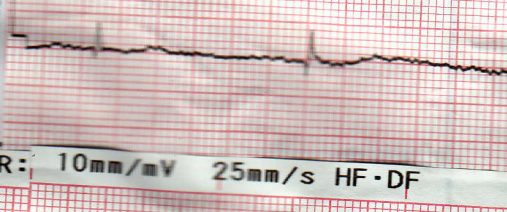

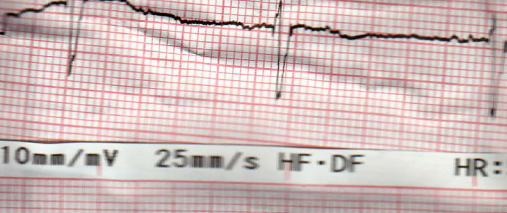

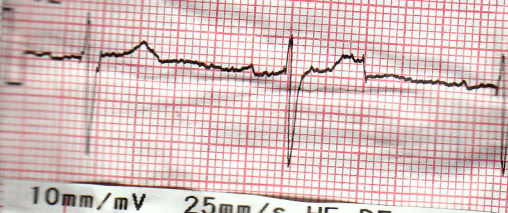

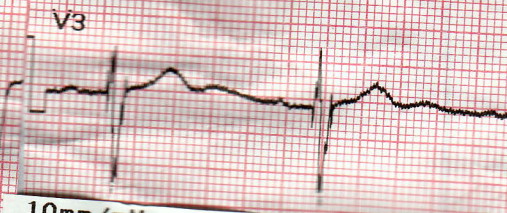

Pwave : _____
PR Interval : _____
QRS Interval : _____
QT Interval : _____
Interpretation: _____

Atrial rate : _____
Ventricular rate : _____
QRS : _____

Twave : _____
Axis : _____
ST Segment : _____

LEVI G TAN, M.D.
Cardiologist