

ELECTROCARDIOGRAPHIC REPORT

NAME: _____
PATIENT ID: _____

AGE: _____
DATE: _____



10mm/mV 25mm/s HF-DF HR:52



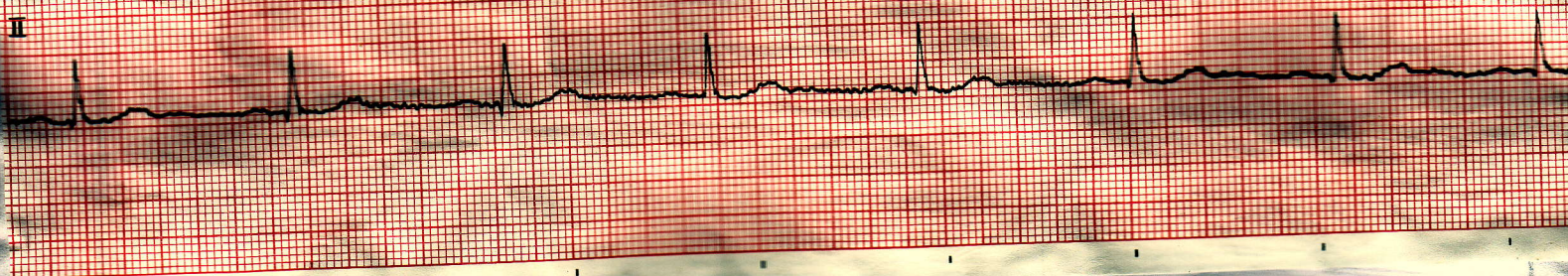

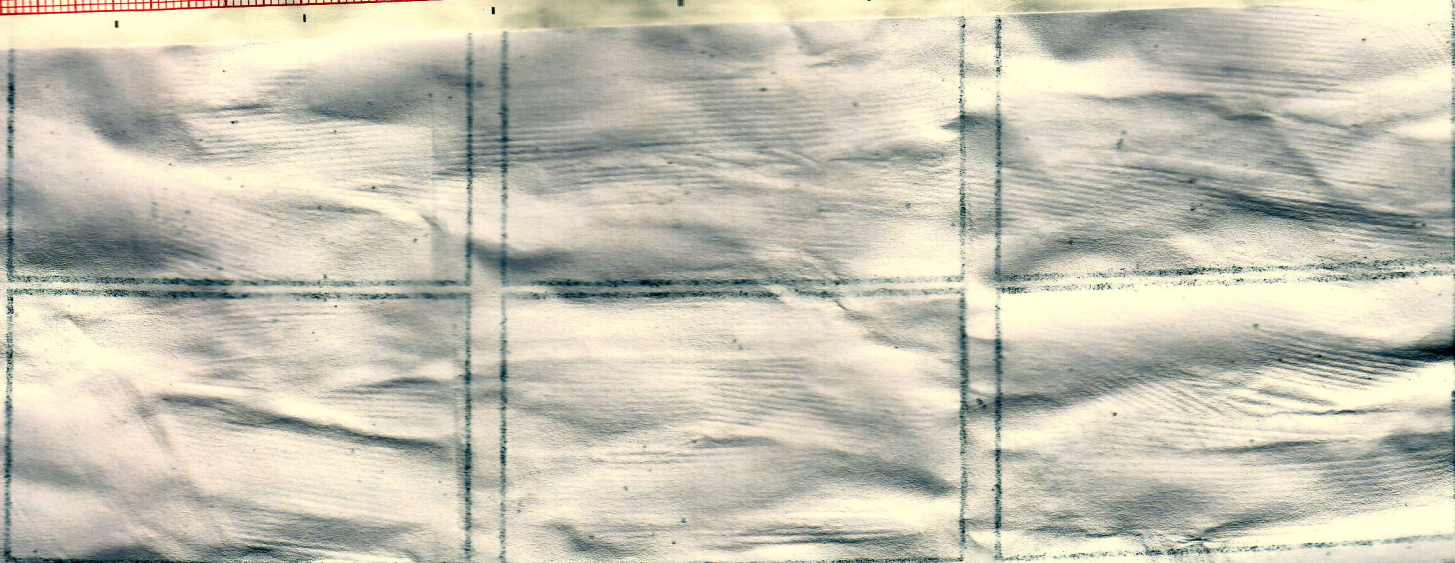

Interpretation: _____
QT interval: _____
QTc interval: _____
ST segment: _____
T wave: _____
QT interval: _____
QTc interval: _____
ST segment: _____
T wave: _____

LEAD II, III, aVF
Catheter